

Henry Ford Health

## Henry Ford Health Scholarly Commons

---

Ophthalmology Articles

Ophthalmology and Eye Care Services

---

4-1-2021

### Ophthalmic Photographers' Society Exhibit, May 2020: Category: Fluorescein Angiography, 1st Place

Anahli J. Vazquez-Galvan

*Henry Ford Health*, avazque2@hfhs.org

Follow this and additional works at: [https://scholarlycommons.henryford.com/ophthalmology\\_articles](https://scholarlycommons.henryford.com/ophthalmology_articles)

---

#### Recommended Citation

Vazquez-Galvan AJ. Ophthalmic Photographers' Society Exhibit, May 2020: Category: Fluorescein Angiography, 1st Place. *J Cataract Refract Surg* 2021; 47(4):551.

This Article is brought to you for free and open access by the Ophthalmology and Eye Care Services at Henry Ford Health Scholarly Commons. It has been accepted for inclusion in Ophthalmology Articles by an authorized administrator of Henry Ford Health Scholarly Commons.

## REFERENCES

1. Wang C, Horby PW, Hayden FG, Gao GF. A novel coronavirus outbreak of global health concern. *Lancet* 2020;395:470–473
2. Caetano R, Silva AB, Guedes ACCM, de Paiva CCN, da Rocha Ribeiro G, Santos DL, da Silva RM. Challenges and opportunities for telehealth during the COVID-19 pandemic: ideas on spaces and initiatives in the Brazilian context. *Cad Saude Publica* 2020;36:e00088920
3. Rath S, Tsui E, Mehta N, Zahid S, Schuman JS. The current state of teleophthalmology in the United States. *Ophthalmology* 2017;124:1729–1734
4. Williams AM, Kalra G, Commiskey PW, Bowers EMR, Rudolph BR, Pitcher MD, Dansingani KK, Jhanji V, Nischal KK, Sahel JA, Waxman EL, Fu R. Ophthalmology practice during the coronavirus disease 2019 pandemic: the University of Pittsburgh experience in promoting clinic safety and embracing video visits. *Ophthalmol Ther* 2020;9:1–9

**Disclosures:** None of the authors have a financial or proprietary interest in any material or method mentioned.

## Ophthalmic Photographers' Society Exhibit, May 2020

### Category: Fluorescein Angiography, 1st Place



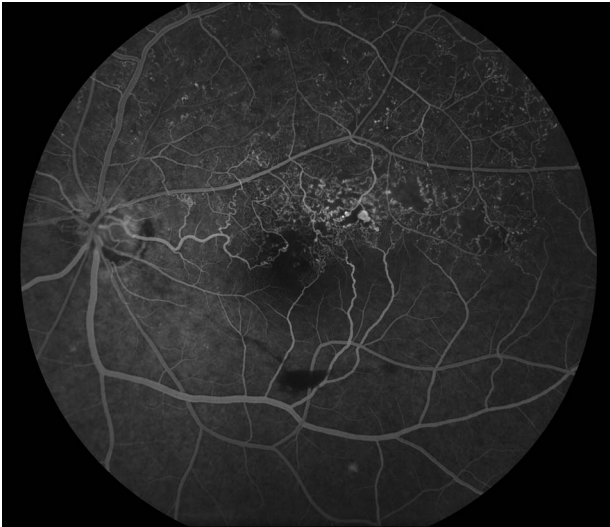

### BRANCH RETINAL VEIN OCCLUSION

The OPS annual exhibit, presented during the ASCRS • ASOA Annual Meeting, is sponsored by the ASCRS. Published with the permission of the photographer.

**Anahli Jazhmin Vazquez-Galvan**  
*Henry Ford Health System*  
*Detroit, Michigan, USA*